

0932505-062901

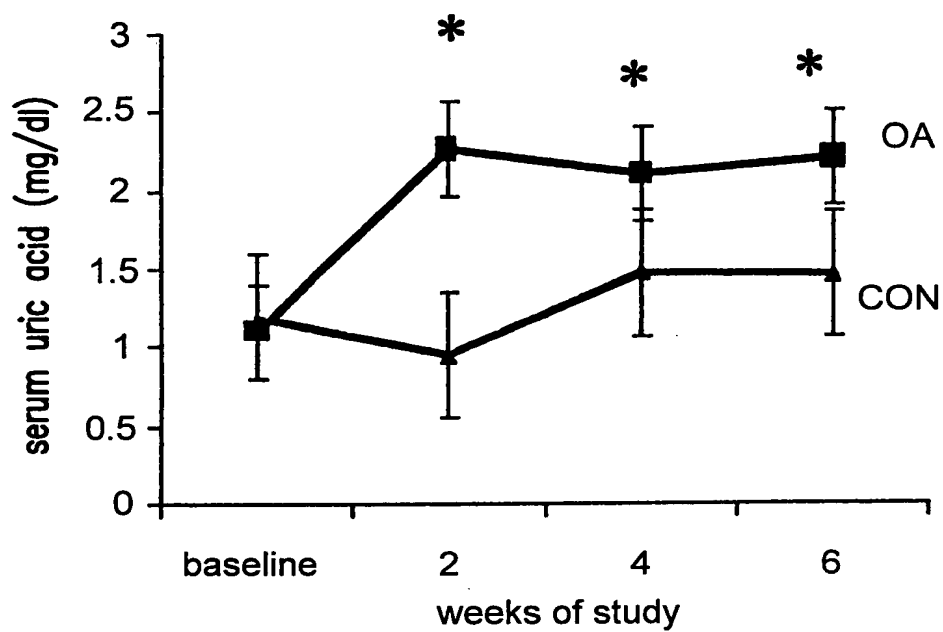

FIG. 1A

This micrograph shows a high-magnification view of a tissue section. The field is densely packed with small, dark-staining nuclei, indicating a high cellular density. There are several larger, pale, and somewhat amorphous areas scattered throughout, which may represent areas of necrosis or cellular debris. The overall texture is granular and complex.

FIG. 1D

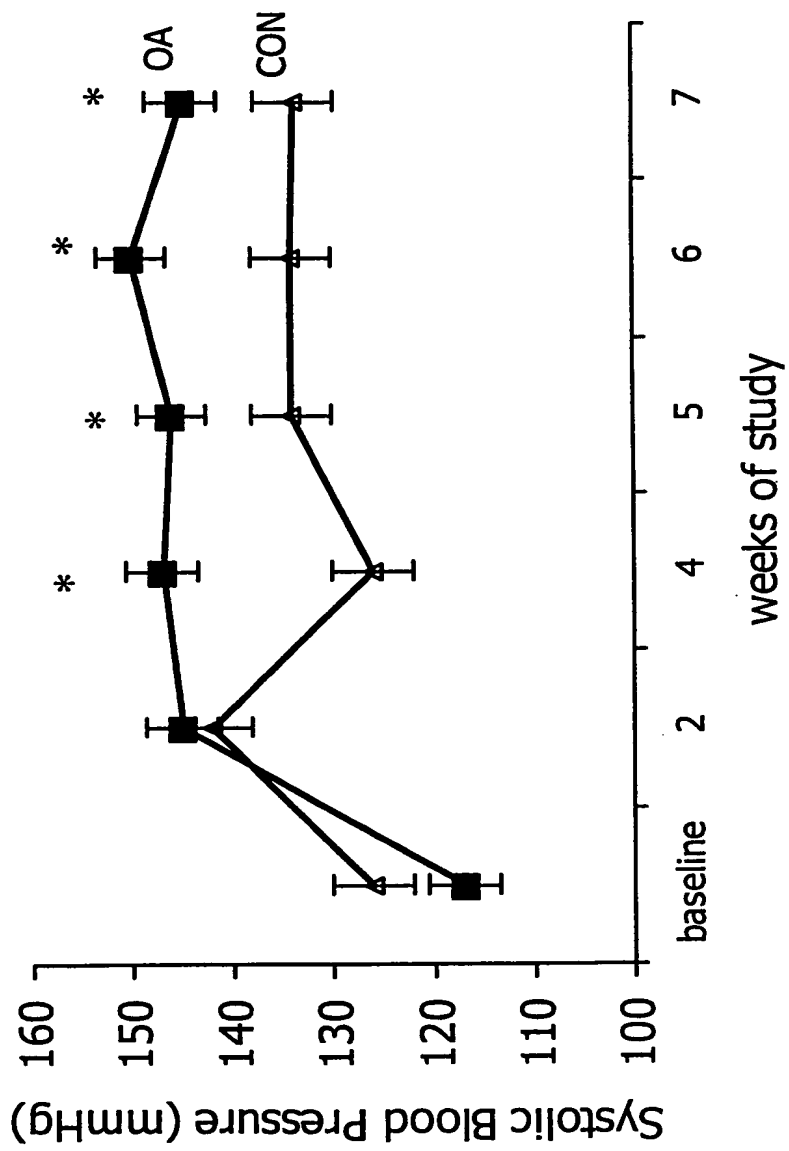

FIG.2

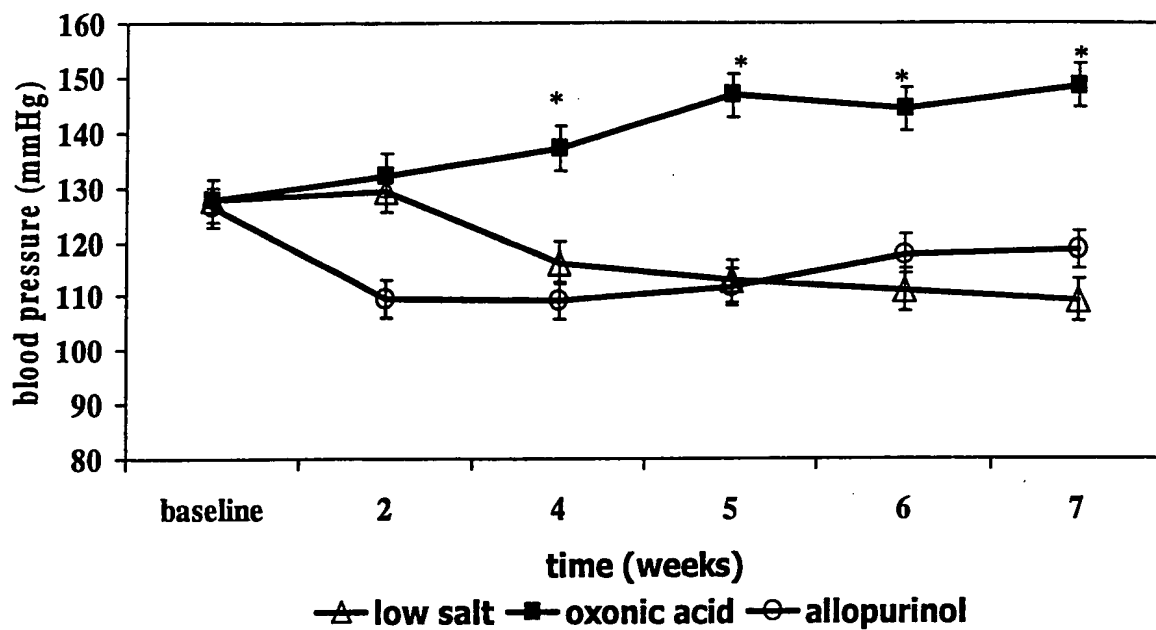

FIG. 3A

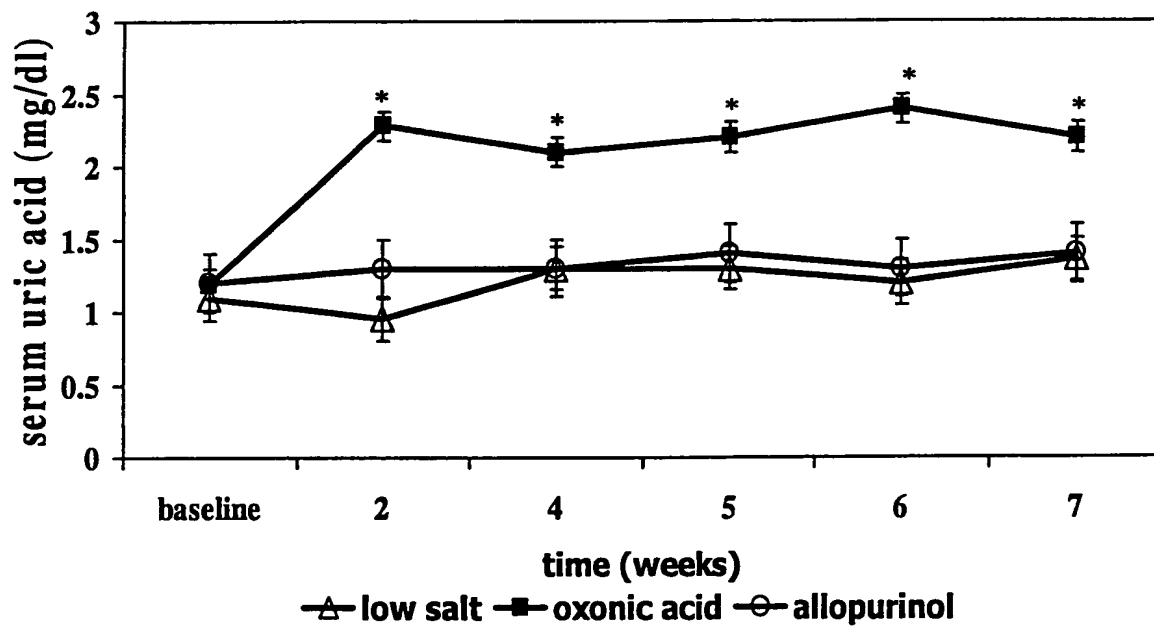

FIG. 3B

FOB290" 50526860

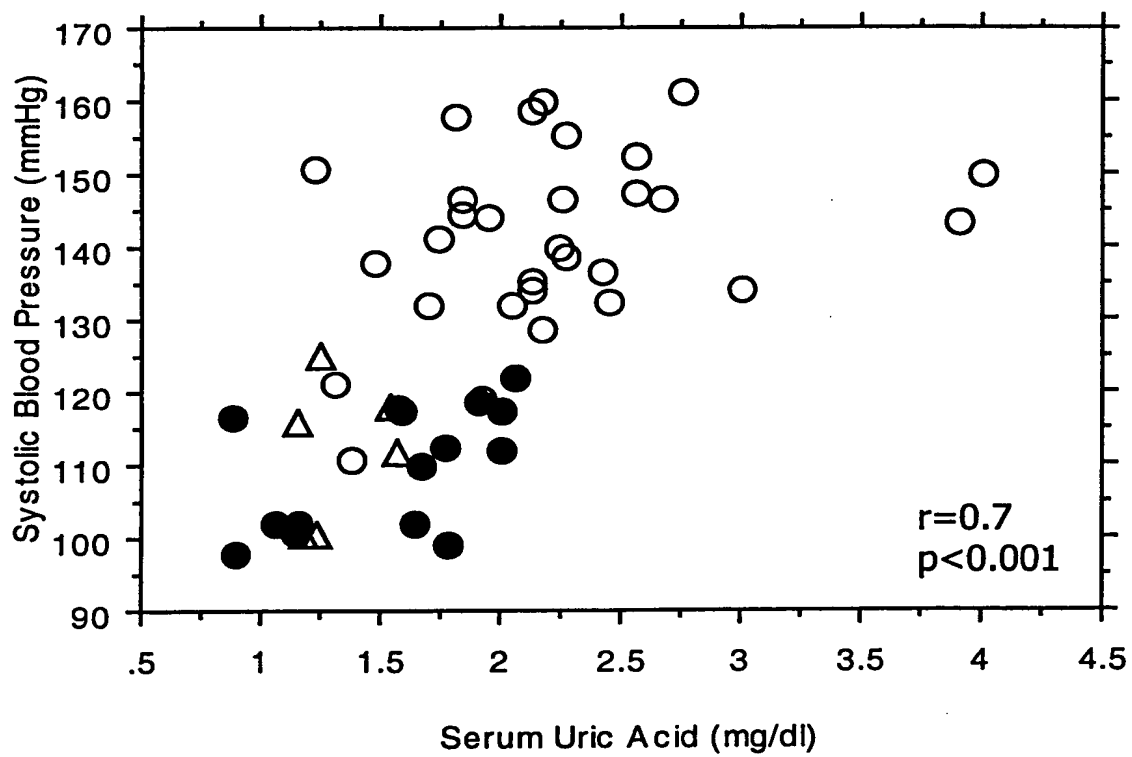

FIG.4

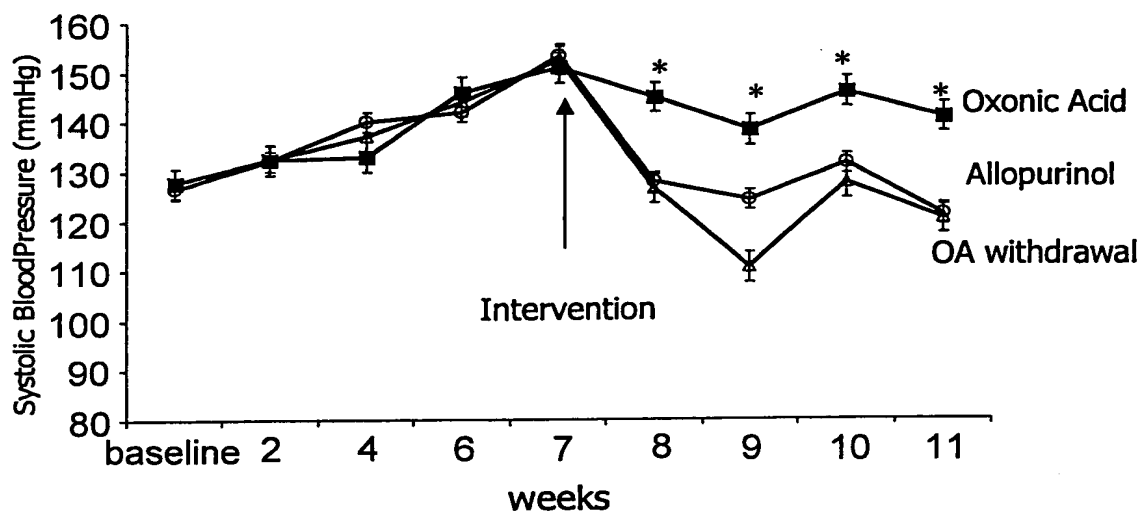

FIG. 5A

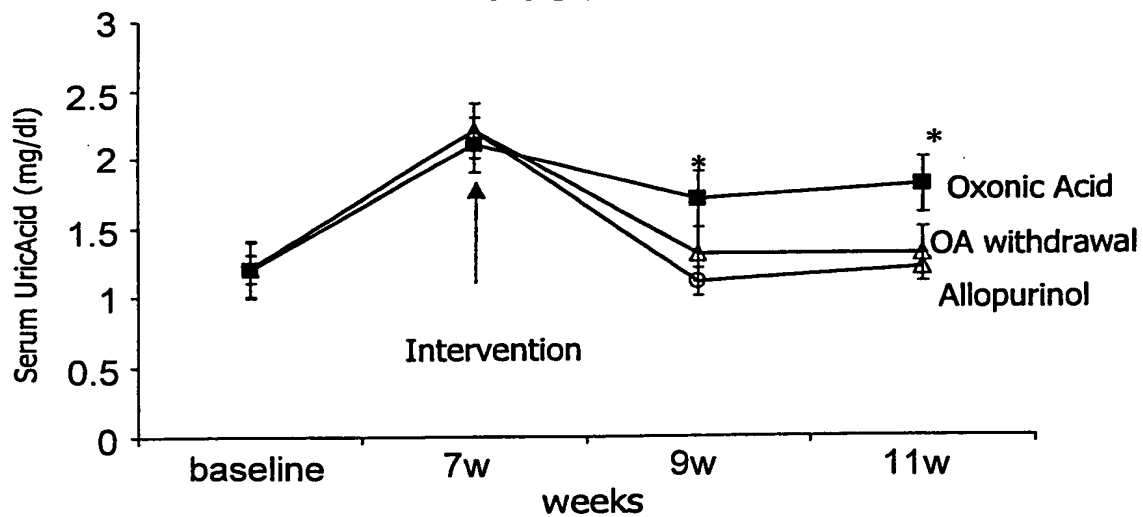

FIG. 5B

FIG. 6A

FIG. 6B

FIG. 6C

108290" 50526860

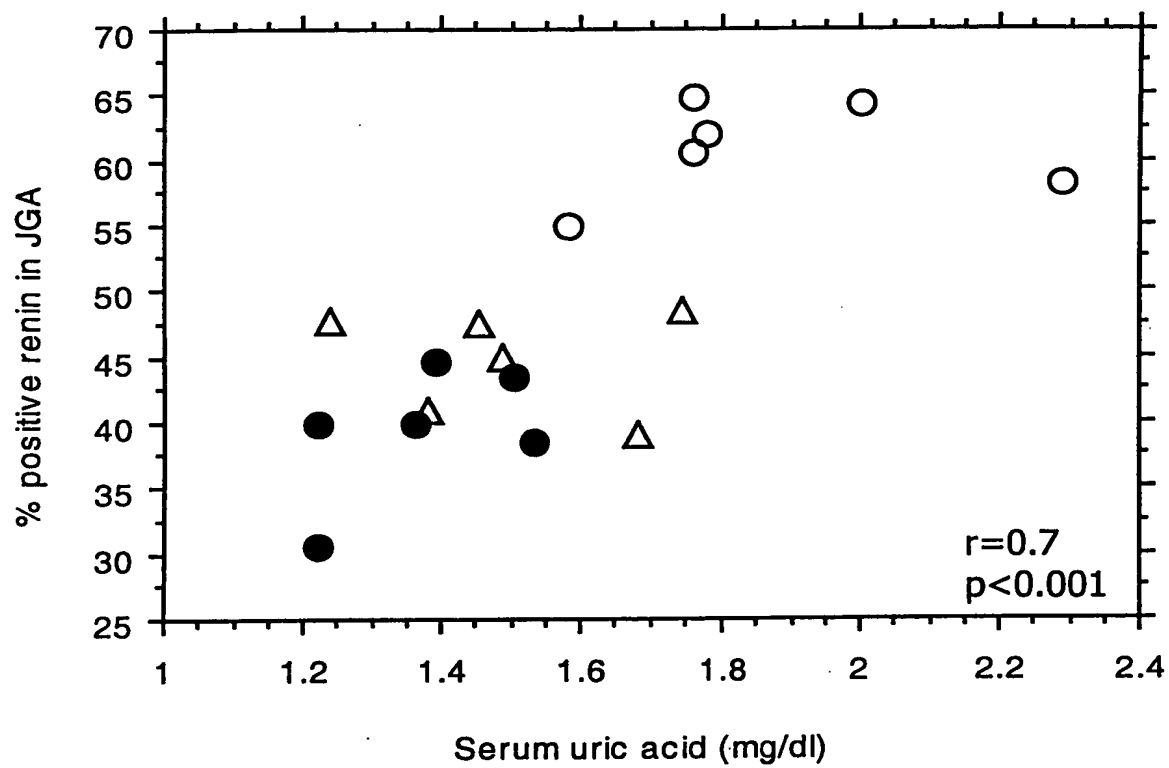

FIG.7

106290" 50526860

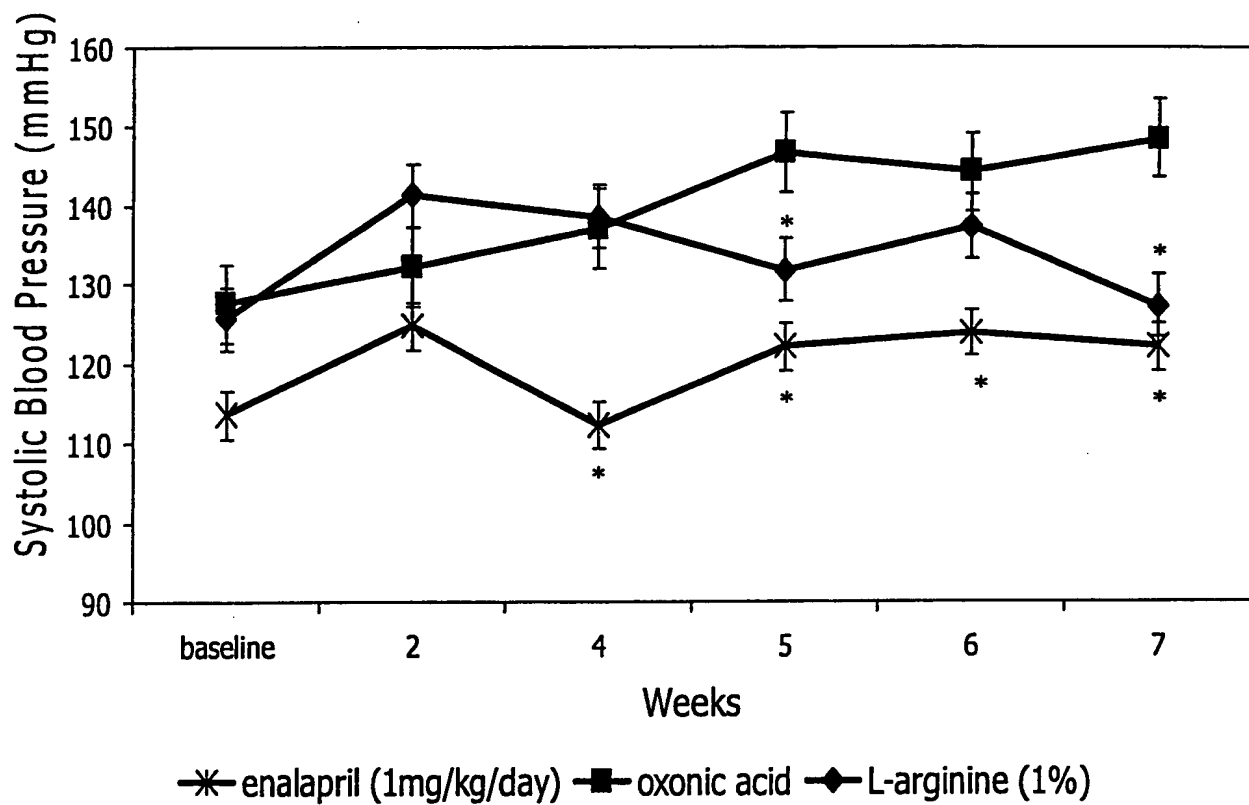

FIG.8

09892505 .062801

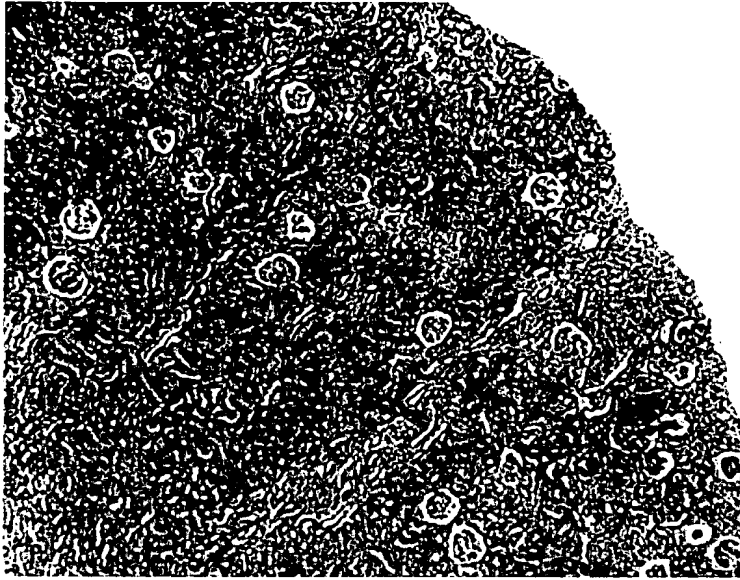

FIG.9A

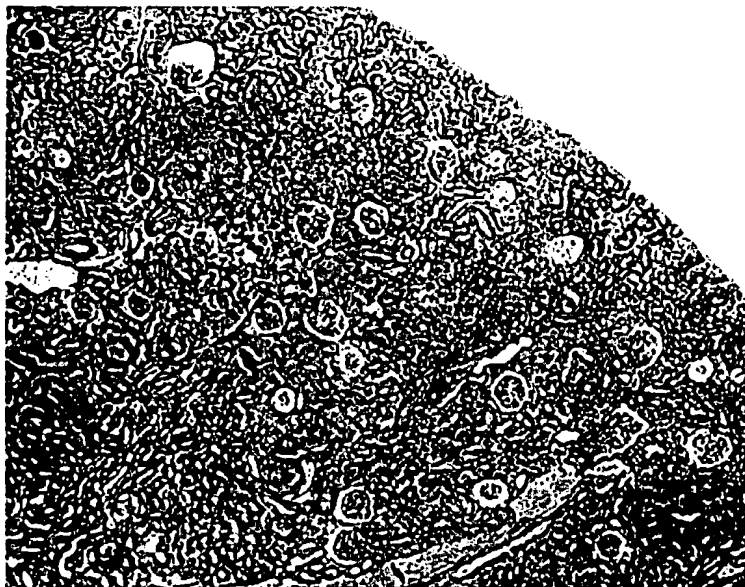

FIG.9B



FIG. 9C



FIG. 9D

FIG. 9E

FIG. 9F



FIG. 9G



FIG. 9H

00892505.062801

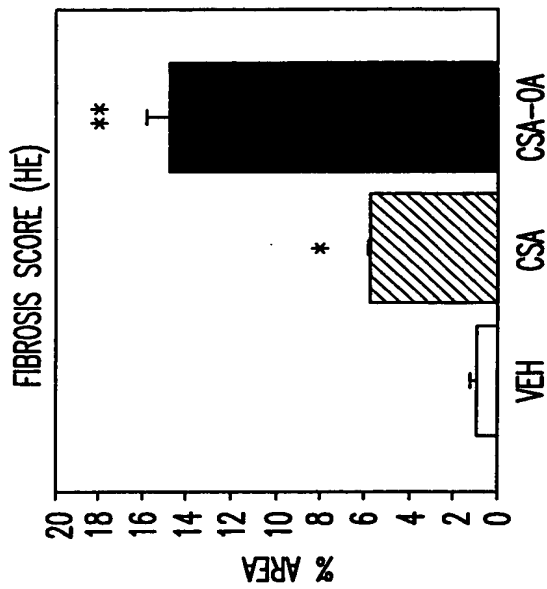

FIG. 10A

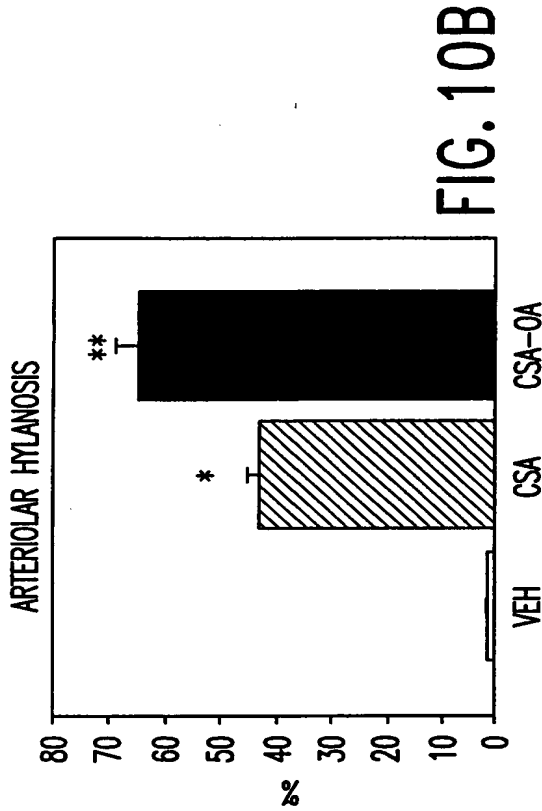

FIG. 10B

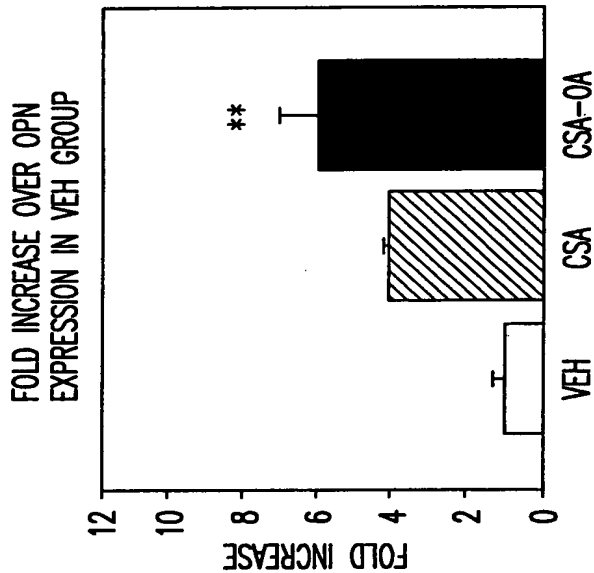

FIG. 10C

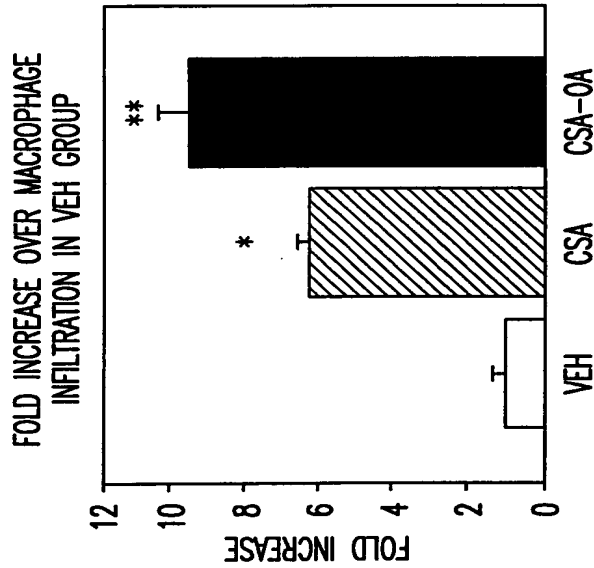

FIG. 10D

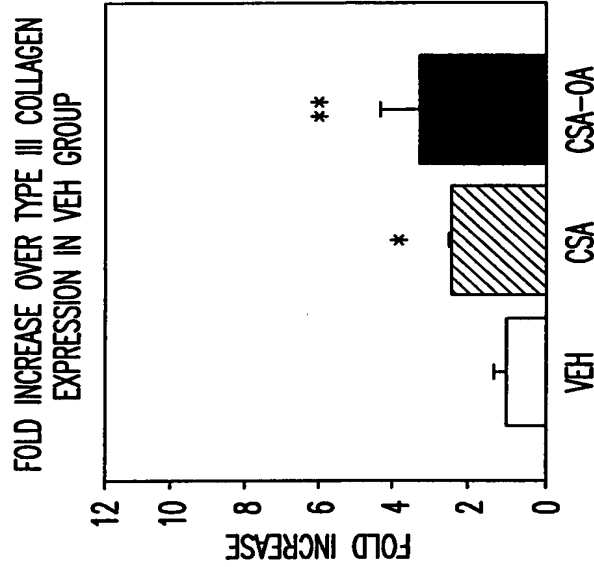

FIG. 10E